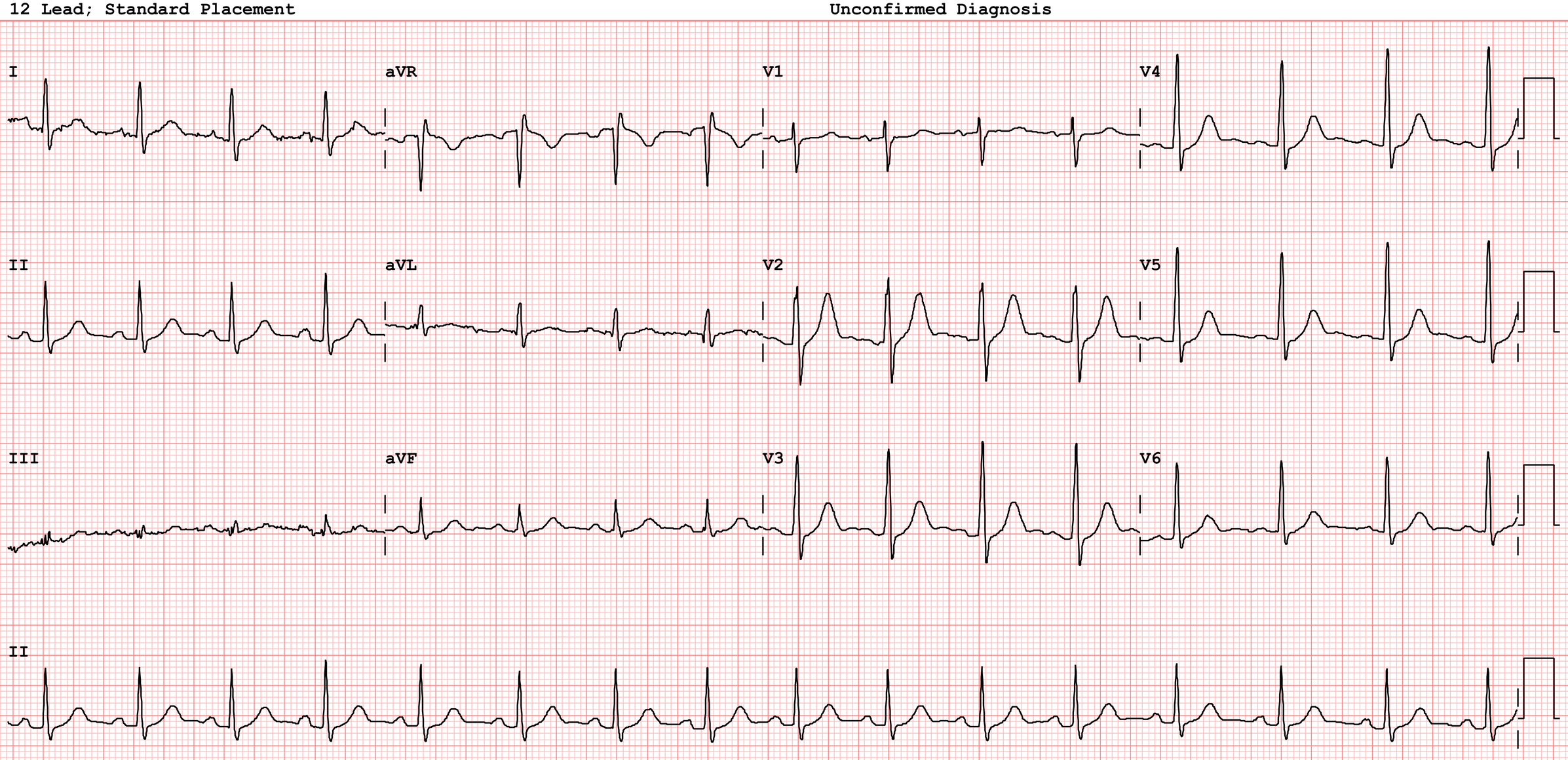
KANDUKURI VENU 24/08/2021 19:37:19

44 Years Male SRINIVASA HEART CENTRE,HNK,WGL.

Rate	95	. SINUS RHYTHM	normal P axis, V-rate 50- 99
RR	632	. ABNORMAL R-WAVE PROGRESSION, EARLY TRANSITION	QRS area>0 in V2
PR	156		
QRSD	93		
QT	336		
QTcB	423		
QTcF	392		
--AXIS--			
P	56		
QRS	40		
T	43		

- OTHERWISE NORMAL ECG -

12 Lead; Standard Placement Unconfirmed Diagnosis



Device: Speed: 25 mm/sec Limb: 10 mm/mV Chest: 10.0 mm/mV F 60~ 0.15-150 Hz 100B CL P?